



Journal of Pediatric Endocrinology and Diabetes

Article in Press

Clinical Images/Spotters

Unusual clustering of comorbidities in a child with Down syndrome

Vrind Kumar Bhardwaj¹

¹Medical Director, Hormone Clinic, Wright Town, Jabalpur, Madhya Pradesh, India.



*Corresponding author: Vrind Kumar Bhardwaj, Medical Director, Hormone Clinic, Wright Town, Jabalpur, Madhya Pradesh, India.

vrind_b@rediffmail.com

Received: 27 March 2024 Accepted: 01 July 2024 EPub Ahead of Print: 13 September 2024

DOI 10.25259/JPED_11_2024

Quick Response Code:



INTRODUCTION

Long standing, un-treated primary hypothyroidsm in childhood is associated with changes in muscle and gonads.

CASE DESCRIPTION

An 8-year-old child, karyotype confirmed case of Down syndrome, was referred for evaluation of lethargy and sleepiness. The child had clinical stigmata of Down syndrome. He was short (weight Z-score -2.58 and height Z-score -3.74). He had coarse facies with a depressed nasal bridge, a large tongue, dry skin, and a dull expression. His voice was hoarse. His movements were slow. The clinical picture was consistent with severe hypothyroidism. Muscles were bulky, particularly the calf muscles and thigh muscles, and firm on palpation [Figure 1a]. He had difficulty getting up from the floor with slowness of movements. He was unable to stand straight and kept his knees and hips partially flexed [Figure 1b]. He also had difficulty lifting his arms above head. His testes appeared to be large. His Tanner SMR staging was G2P1A1, testes were

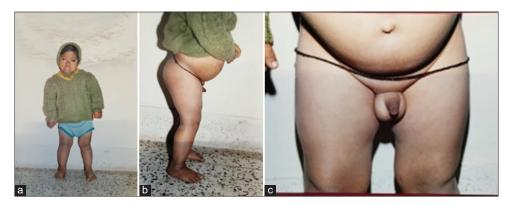

Figure 1: 8-year-old boy with Down syndrome with primary hypothyroidism - pre-treatment: (a) Frontal view, (b) Bulky muscles, (c) Enlarged testes.

This is an open-access article distributed under the terms of the Creative Commons Attribution-Non Commercial-Share Alike 4.0 License, which allows others to remix, transform, and build upon the work non-commercially, as long as the author is credited and the new creations are licensed under the identical terms. ©2024 Published by Scientific Scholar on behalf of Journal of Pediatric Endocrinology and Diabetes

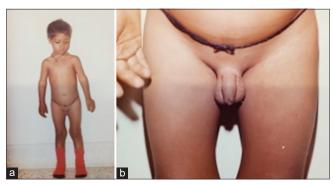

Figure 2: 8-year-old boy with Down syndrome with primary hypothyroidism - post-treatment: (a) Frontal view, (b) Testes.

5–6 mL in size (against normal pre-pubertal size of <4 mL) [Figure 1c]. The laboratory investigations showed the following: Hb 9.1 g/dL, total T4 <1.5 µg/dL, total T3 <40 pg/mL, TSH >100 mU/L, and anti-TPO antibody 86 IU/ mL (normal <40), LH 0.3 IU/L, FSH 4.2 IU/L, testosterone <0.025 ng/dL, and creatinine phosphokinase (CPK) 350 U/L (normal up to 250 U/L). Skeletal maturation as per Greulich and Pyle Atlas was 4.5 years.

He was diagnosed with Down syndrome with hypothyroidism, (Kocher-Debre-Semelaigne syndrome) and myopathy peripheral pseudo-precocity (Van Wyk-Grumbach syndrome). He was started on treatment with levothyroxine 62.5 µg daily with other supportive measures. Followup after 3 months showed reduction in weight, increase in height, improvement in facies and skin with better movements, reduction in muscle bulk and reduction size of testes (3 mL both sides). Biochemistry showed reduction in CPK (104 IU/L) and improvement in thyroid hormone profile (total T4 6.5 µg/dL, total T3 102 pg/mL, and TSH 7.31 mU/L). The dose of levothyroxine was increased to 75 μg/day after 3 months. The changes in muscle and gonads were reversed by levothyroxine supplementation as seen in post-treatment pictures [Figures 2a and b].

DISCUSSION

The case study describes uncommon co-morbidities, hypothyroid myopathy and pseudo-precoicious puberty, in long standing untreated primary hypothyroidism in a child with Down syndrome.

CONCLUSION

Changes in muscle metabolism due to hypothyroidism lead to bulky and weak muscles. Primary hypothyroidism is associated with elevated TSH which can cross react with FSH receptor leading to precocious gonad activity.

Ethical approval

The Institutional Review Board approval is not required.

Declaration of patient consent

The authors certify that they have obtained all appropriate patient consent.

Financial support and sponsorship

Nil.

Conflicts of interest

There are no conflicts of interest.

Use of artificial intelligence (AI)-assisted technology for manuscript preparation

The authors confirm that there was no use of artificial intelligence (AI)-assisted technology for assisting in the writing or editing of the manuscript and no images were manipulated using AI.

How to cite this article: Bhardwaj VK. Unusual clustering of comorbidities in a child with Down syndrome. J Pediatr Endocrinol Diabetes. doi: 10.25259/JPED_11_2024